

# Halvorson & Hembrough

## ENDODONTICS

Date:

Introducing:

### FOR ENDODONTIC CONSIDERATION

	Molars			Bicuspids		Anteriors						Bicuspids		Molars			
R	1	2	3	4	5	6	7	8	9	10	11	12	13	14	15	16	L
	32	31	30	29	28	27	26	25	24	23	22	21	20	19	18	17	

- ☐ Patient Has Vague Toothache  
Please Evaluate
- ☐ Pulp Was Exposed – Vital
- ☐ Pulp Was Exposed – Devital
- ☐ Pulp Was Exposed – Status  
Questionable

- ☐ X-Ray Revealed Pulpal Involvement
- ☐ X-Ray Revealed Radiolucency
- ☐ Tooth Is Open For Drainage
- ☐ Post Restoration Planned
- ☐ Other:

Comments:

Appointment Time:

Referred by:

Phone:

Please e-mail Form and X-Rays to: [info.hhendo@gmail.com](mailto:info.hhendo@gmail.com)

**Jeffrey P. Halvorson, DDS, MS**  
**Michael W. Hembrough, DDS, MS**

**4355 Sawkaw Drive NE, Grand Rapids, MI 49525**

**Tel: (616) 361-6609 • Fax: (616) 361-6248**

**[info.hhendo@gmail.com](mailto:info.hhendo@gmail.com)**

# Halvorson & Hembrough

## ENDODONTICS



## New Patient Smartphone APP



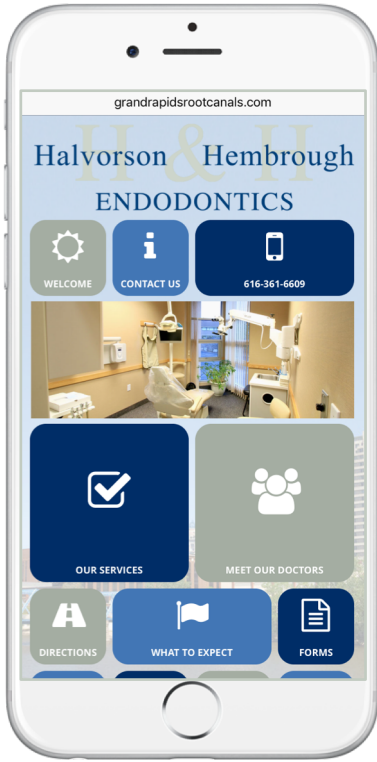

1. Scan QR Code

2. Or Type:

**"grandrapidsrootcanals.com"**

**For APPLE Phones**  
**(Apple Safari Browser)**

Click the "Up Arrow" at the bottom center of the app and then select "Add to Home Screen"

**For ANDROID Phones**  
**(Google Chrome Browser)**

Click the "3 vertical dots" on the top right of your screen and select "Add Shortcut to Home"

## Directions to Our Office



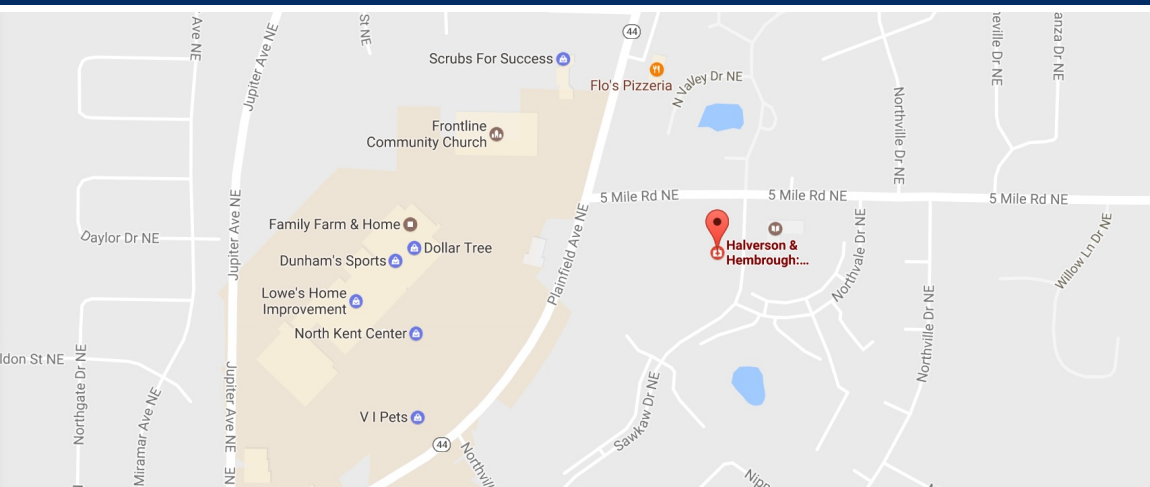

[grandrapidsrootcanals.com](http://grandrapidsrootcanals.com)